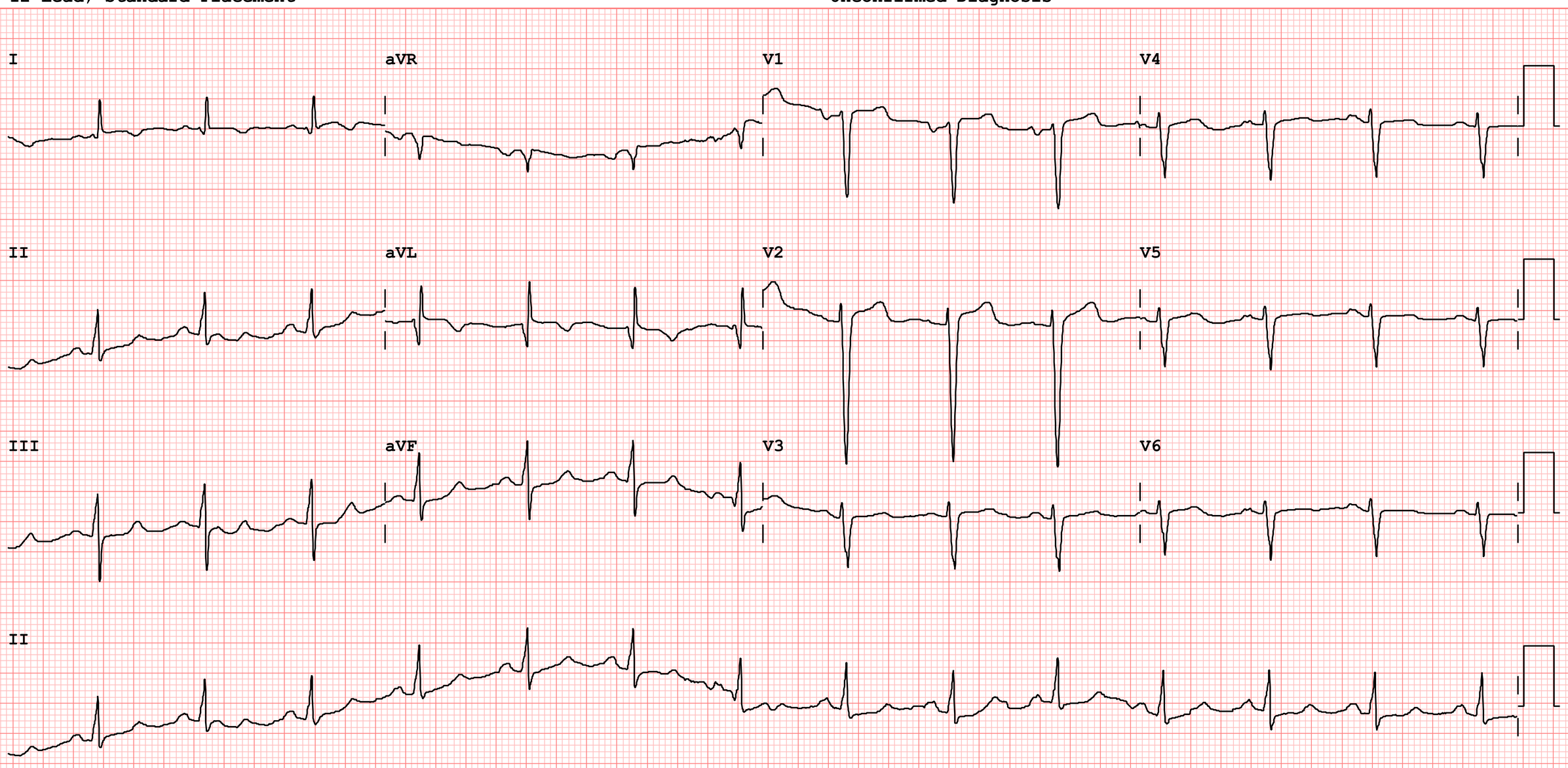
TATABHATLA VENKATA RAMANA RAO 14/07/2021 19:36:51

57 Years Male SRINIVASA HEART CENTRE,HNK,WGL.

Rate	85	. SINUS RHYTHM	normal P axis, V-rate 50- 99
RR	706	. PROBABLE LEFT ATRIAL ENLARGEMENT	P >50mS, <-0.10mV V1
PR	143	. ABNORMAL R-WAVE PROGRESSION, LATE TRANSITION	QRS area<0 in V5/V6
QRSD	99	. BORDERLINE REPOLARIZATION ABNORMALITY	ST dep & abnormal T
QT	387	. BASELINE WANDER IN LEAD(S) II,III,aVF	
QTcB	461		
QTcF	435		
--AXIS--			
P	73		
QRS	49		
T	123		

- BORDERLINE ECG -

12 Lead; Standard Placement Unconfirmed Diagnosis



Device: Speed: 25 mm/sec Limb: 10 mm/mV Chest: 10.0 mm/mV F 60~ 0.15-150 Hz 100B CL P?